

THE USE OF PHI DRESSINGS ON HARD TO HEAL WOUNDS

CHRISTOPHER L. HENDRIX, DPM, FACFAS



Case One

C.J.
60 yo
Diabetes
Neuropathy
Serial Deb.
Off-Loading
Healed with PHI
Drsg



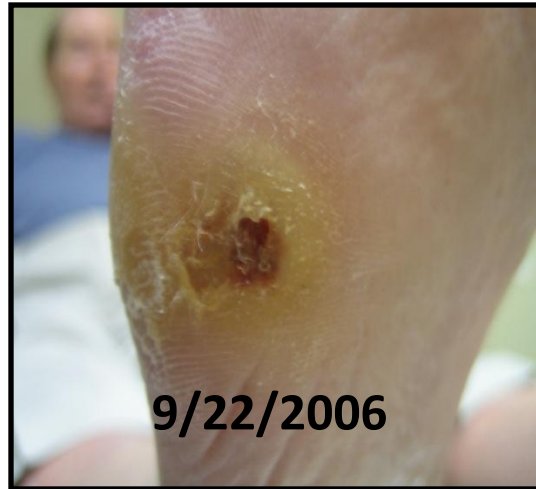

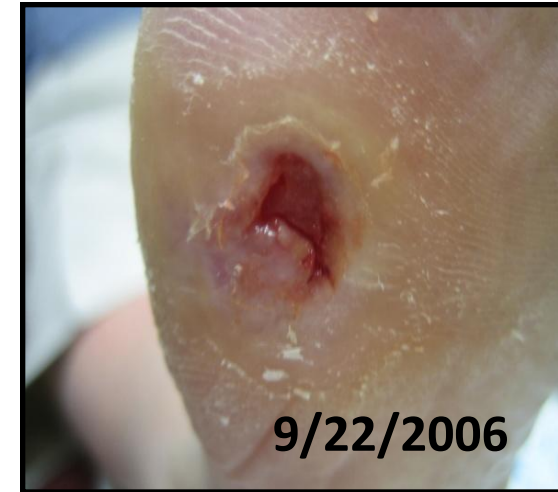

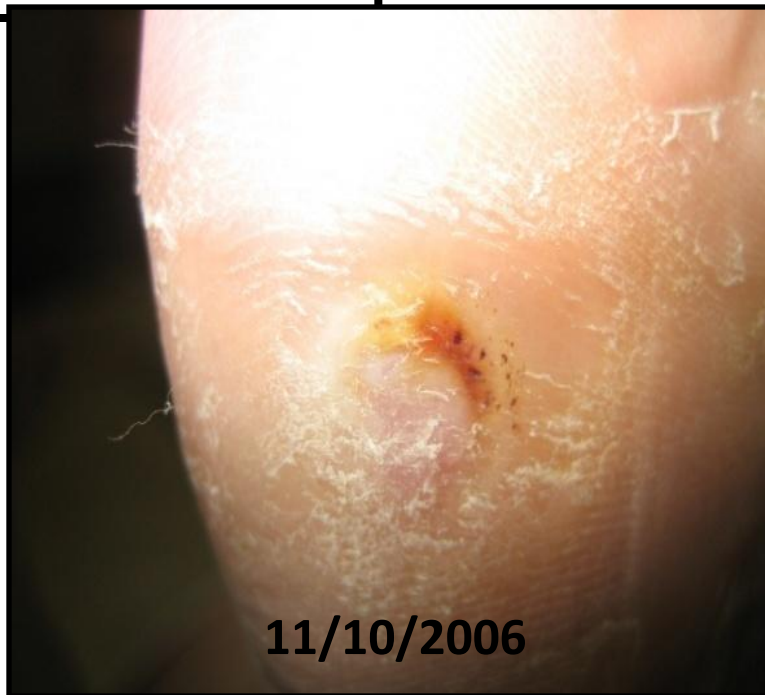

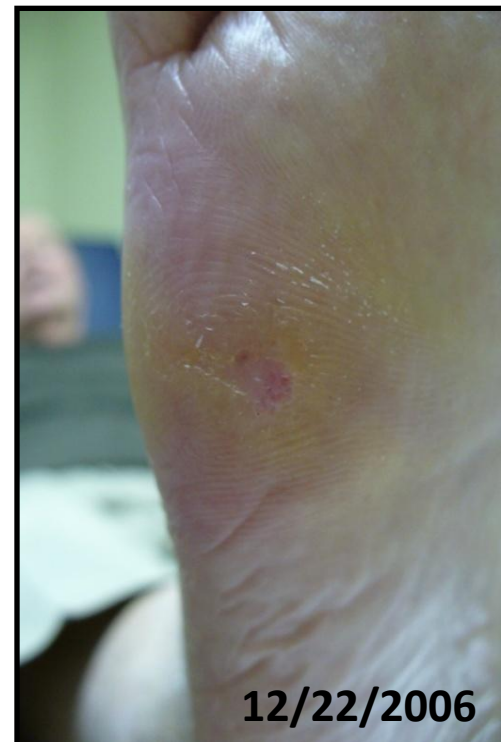

Case Two

T.W.

53 yo Farmer

DM >20 yrs

Grade 3 ulcer – probes

Other txs since July '06

PHI drsg initiated – Jan. '07

Healed 4/6/07



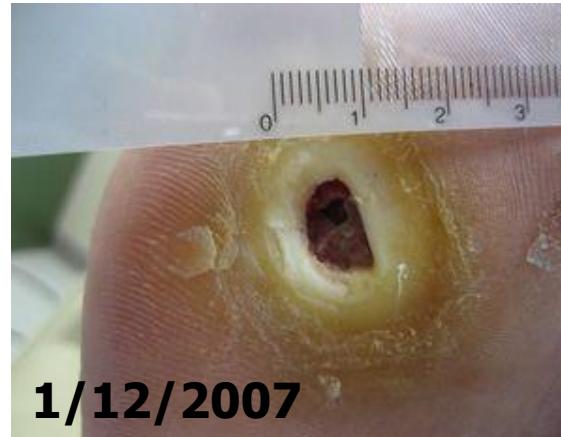

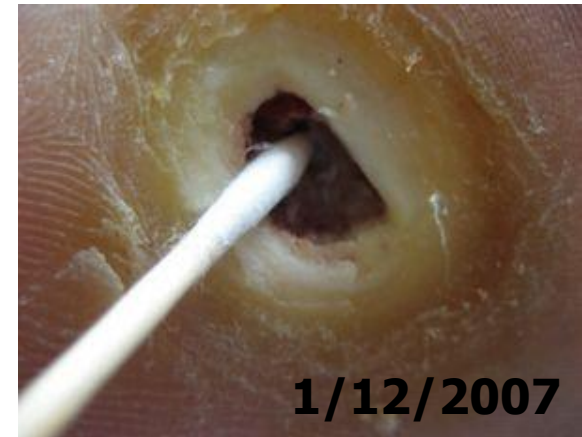

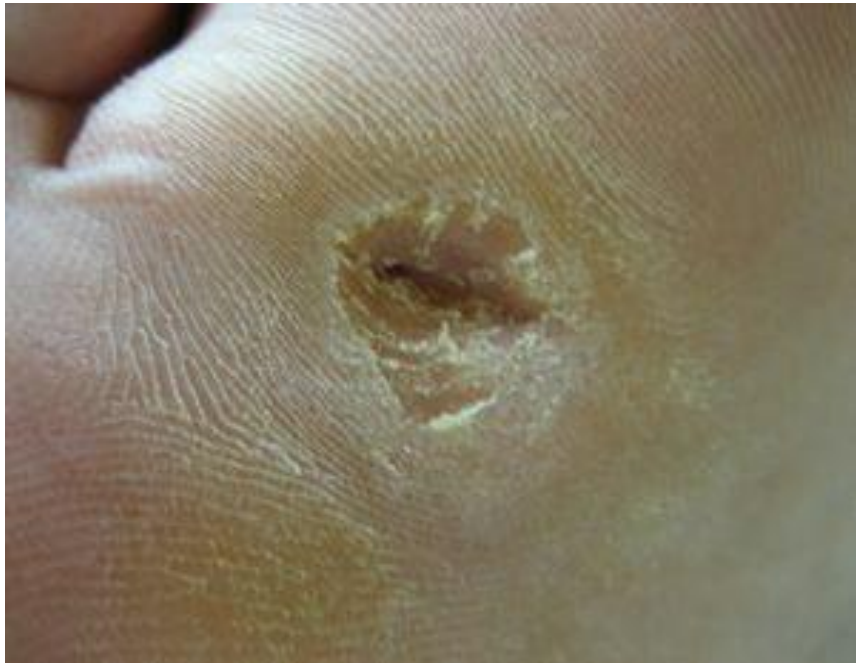

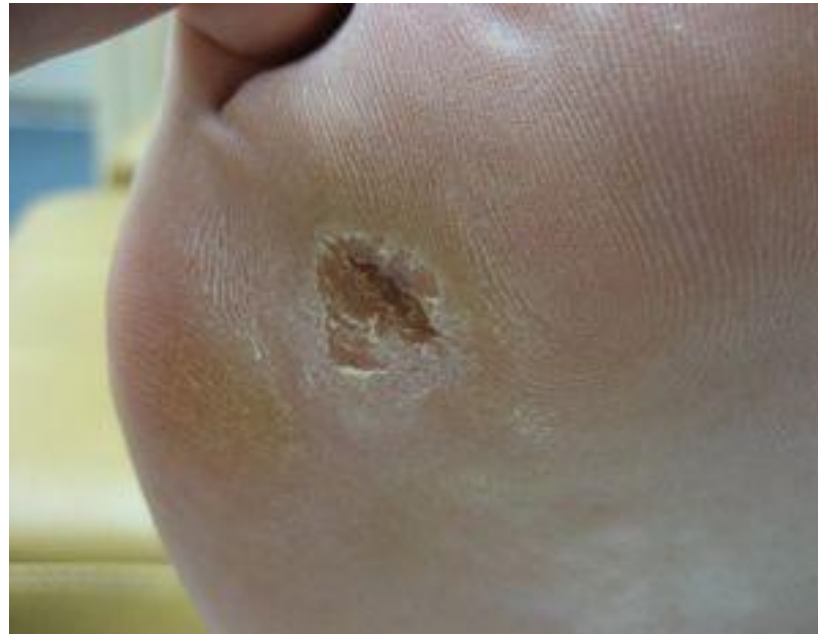

3/27/2007



Case Three



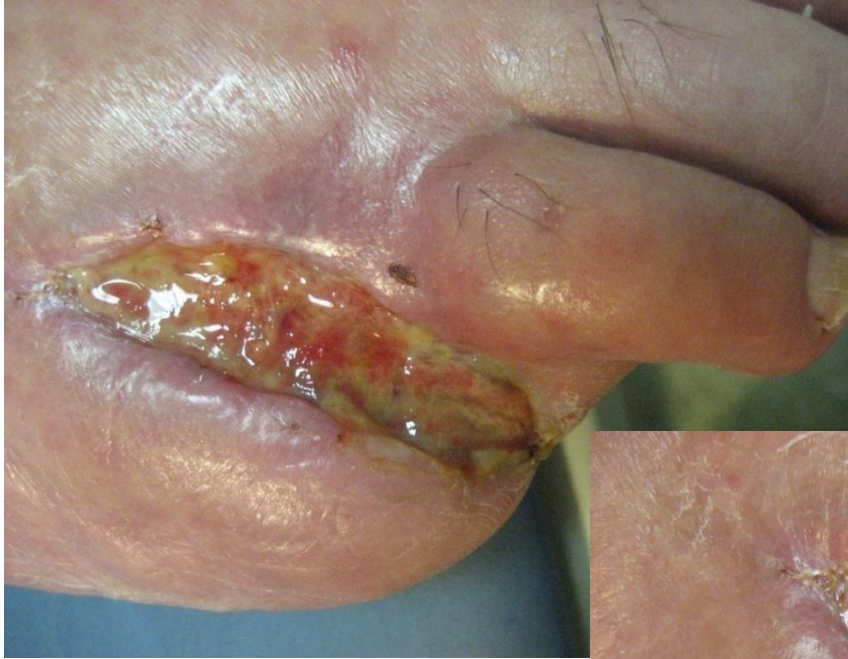

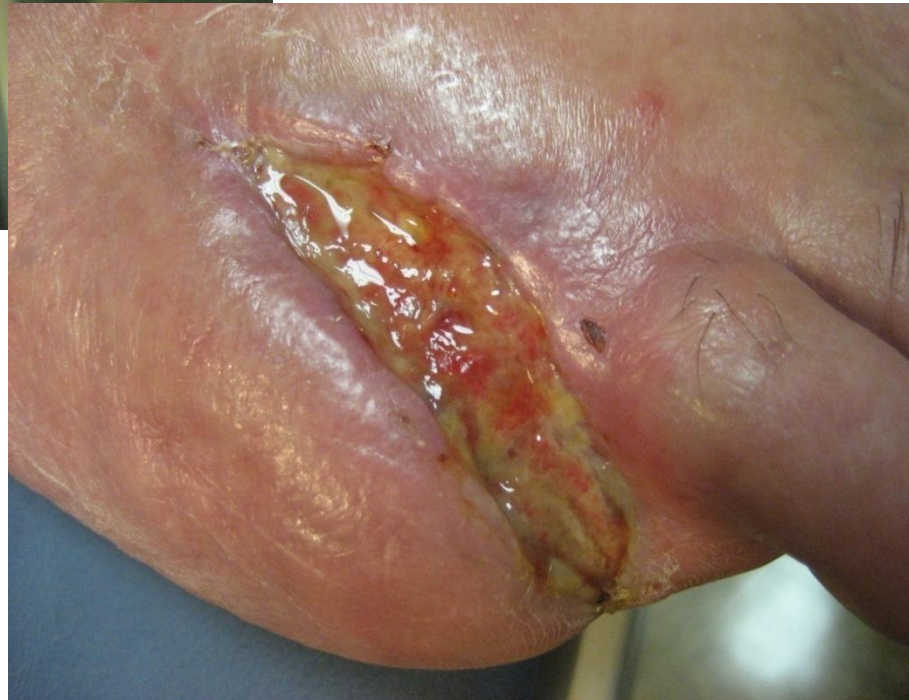

9/6/2007
PHI initiated





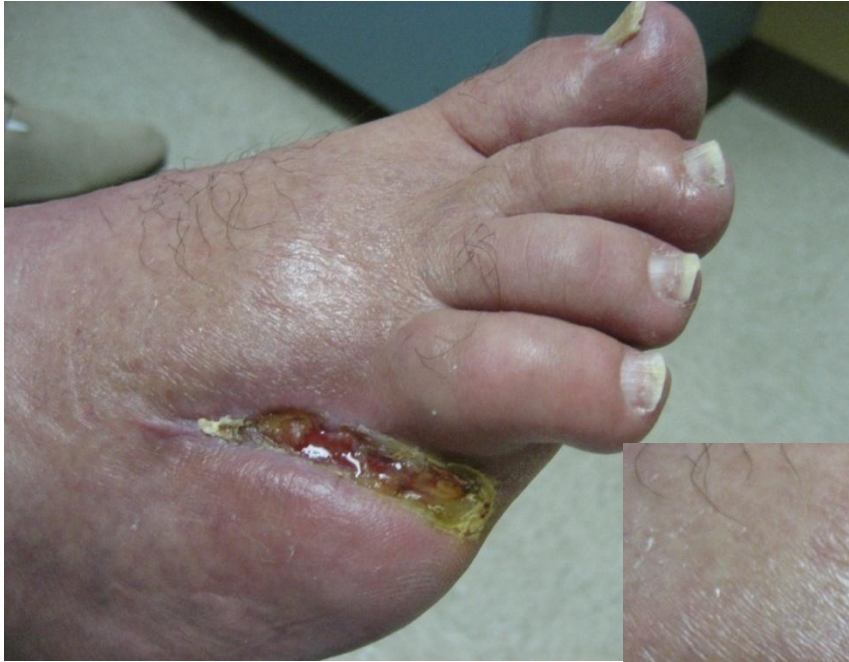

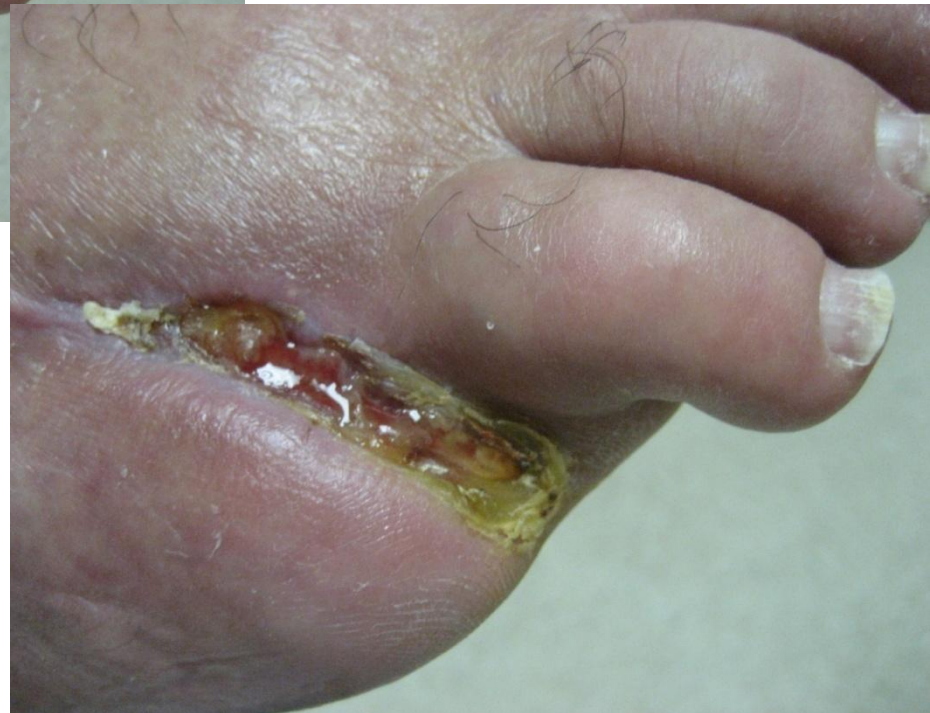

10/04/2007





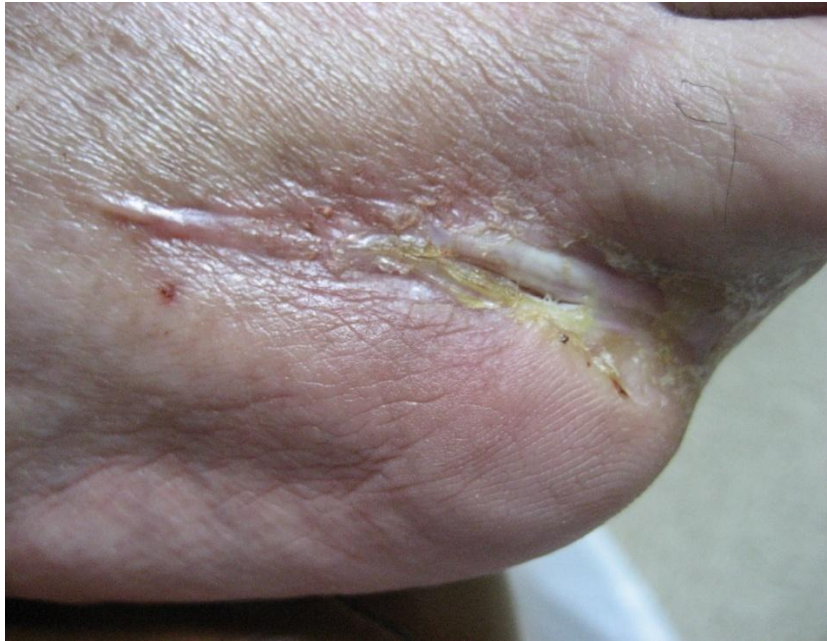

12/04/2007



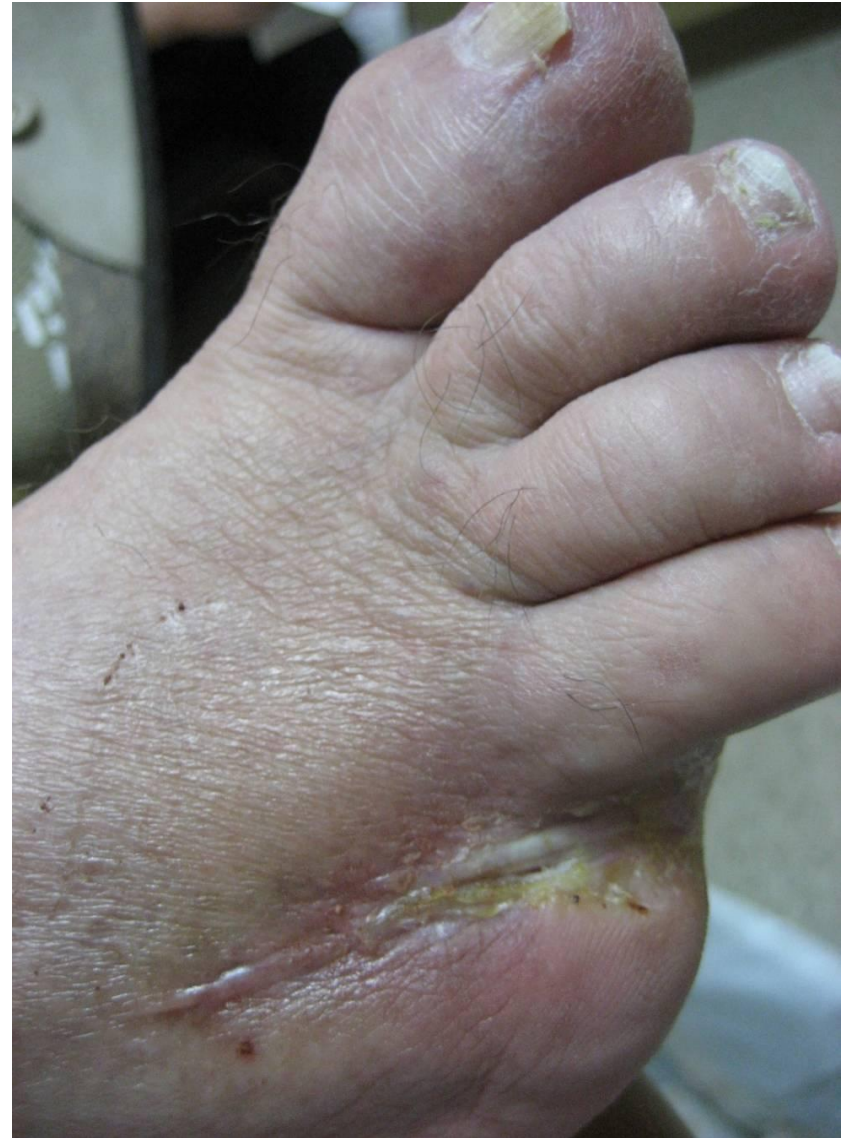

Case Four





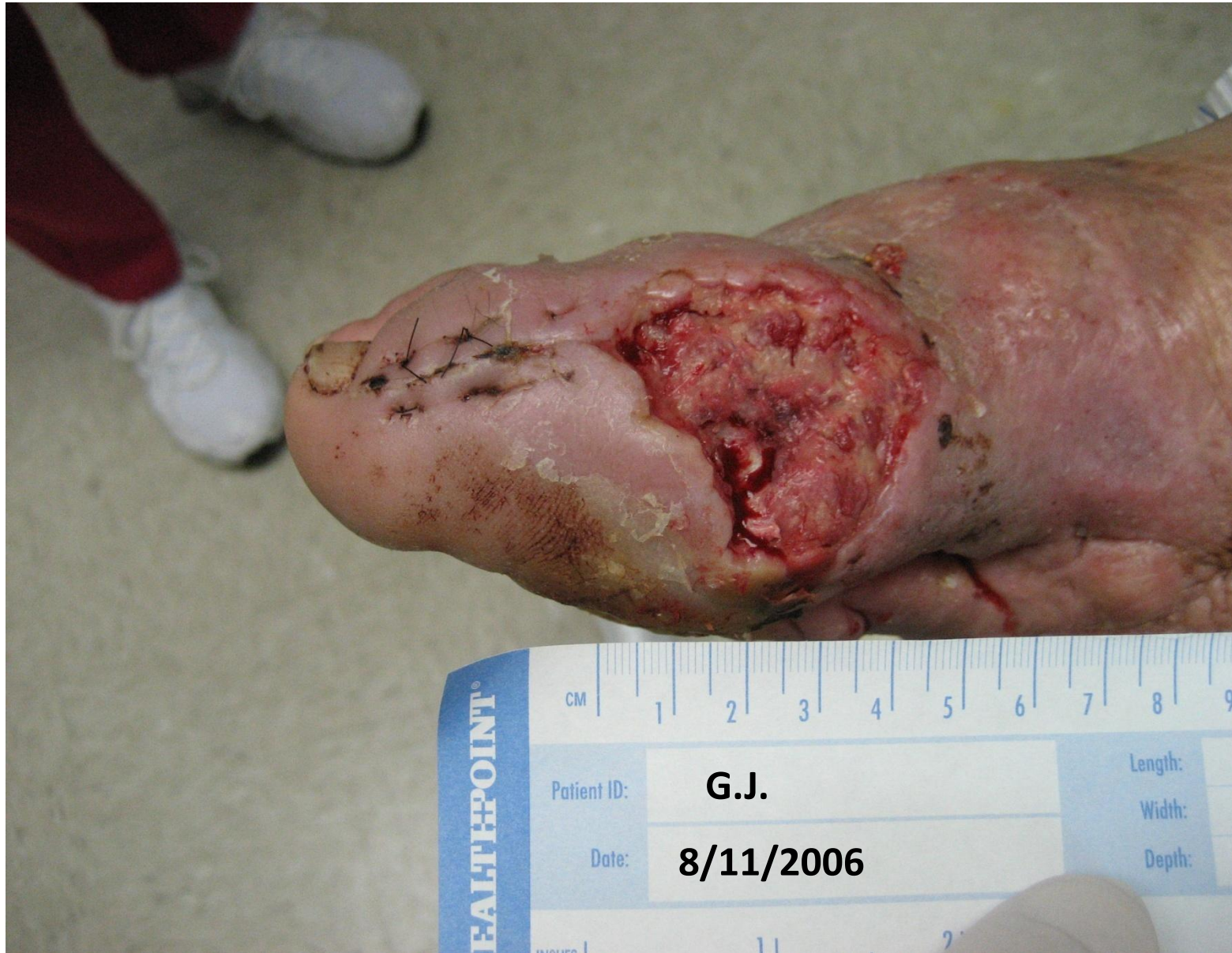

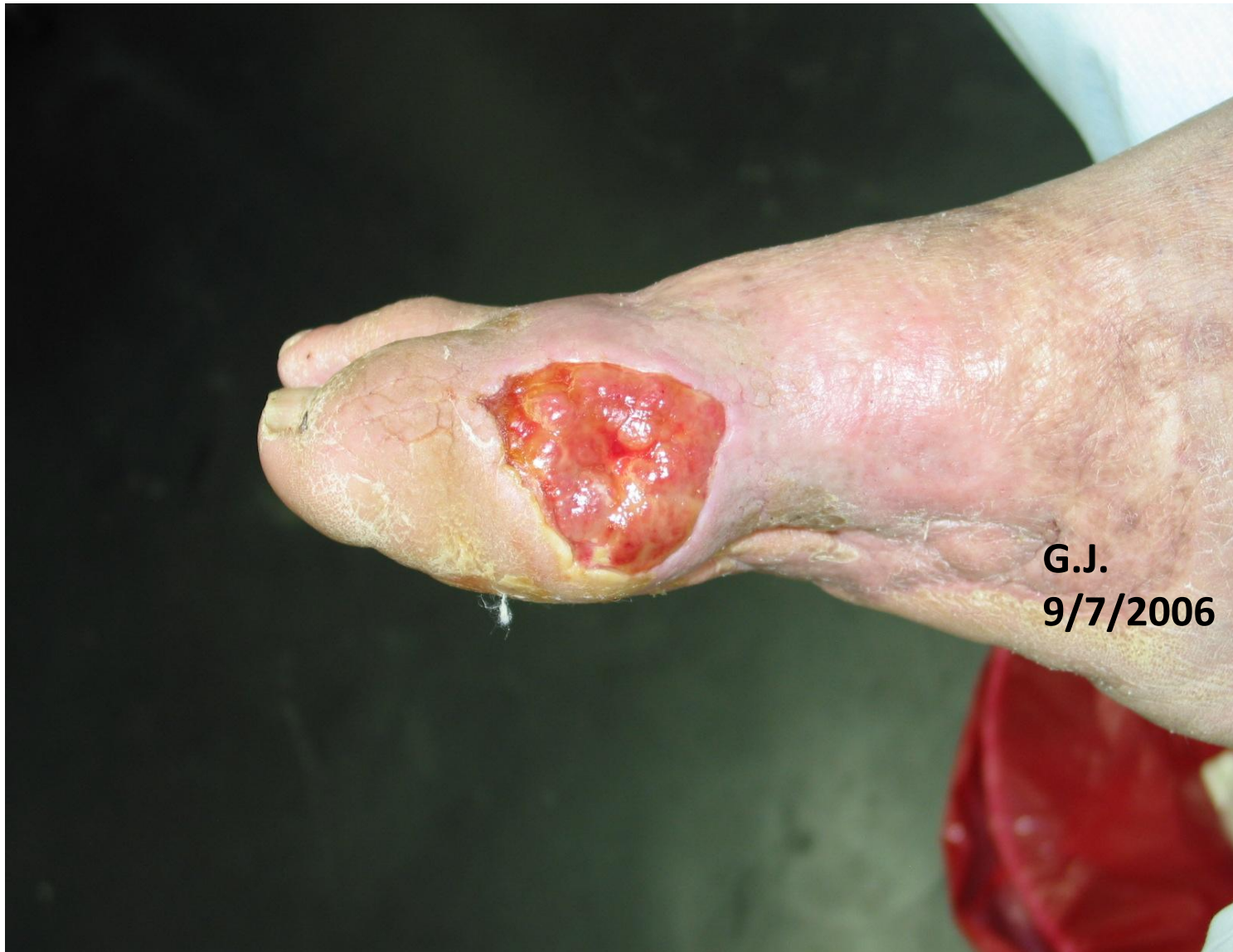

G.J.
9/7/2006





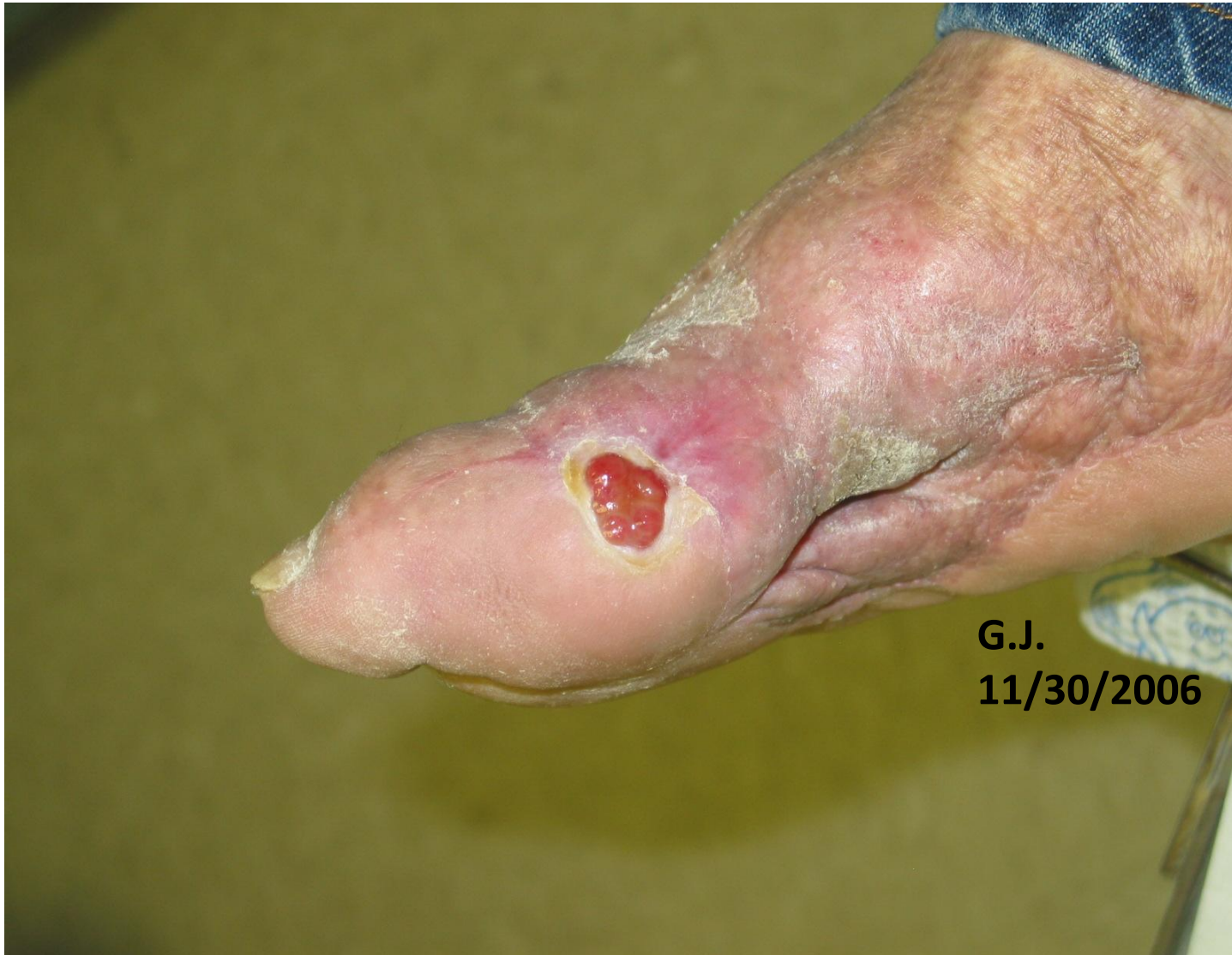

G.J.
11/30/2006







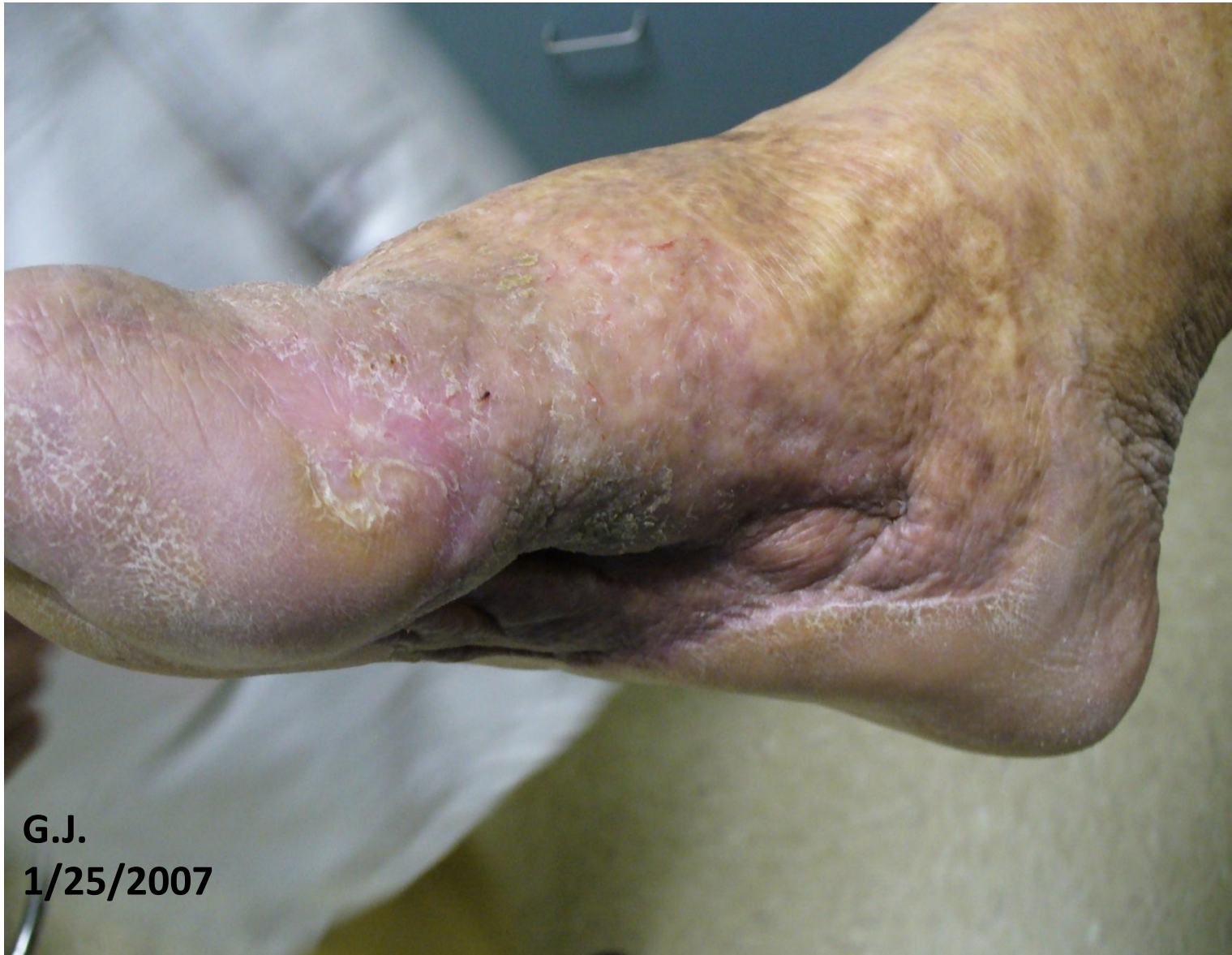

G.J.
1/25/2007







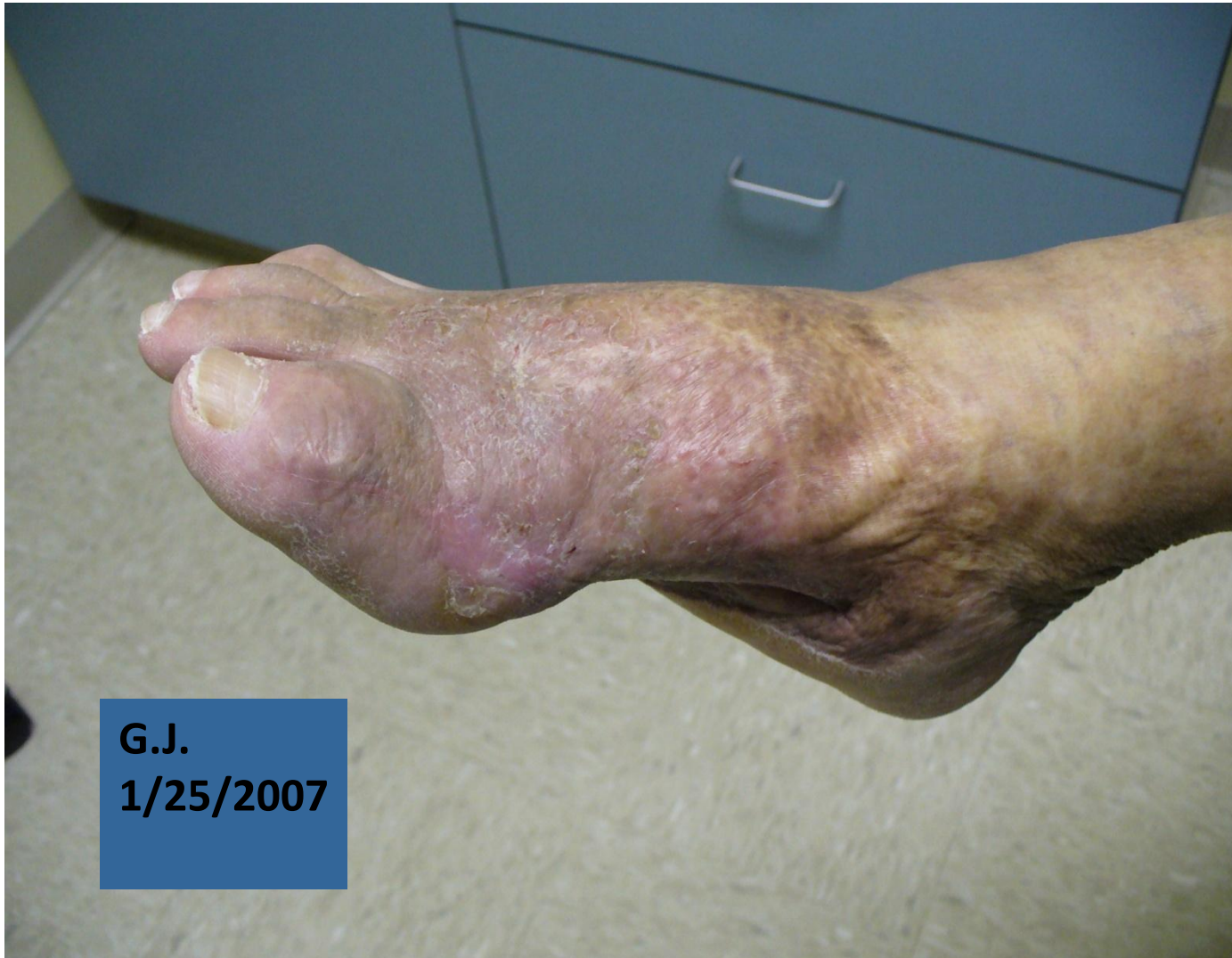

Case Five



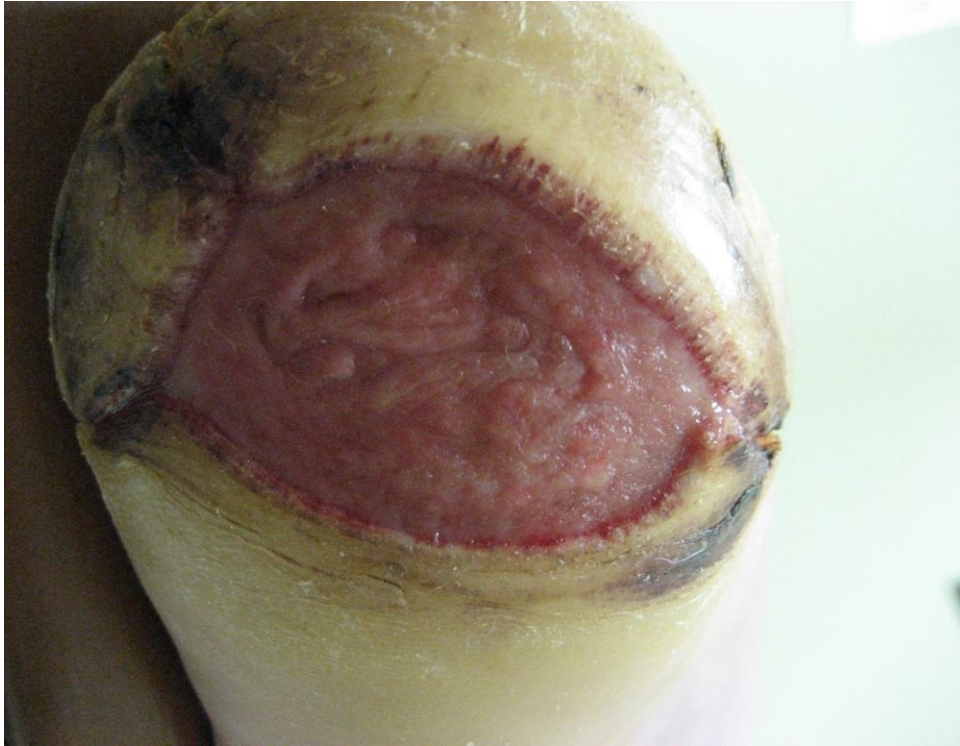

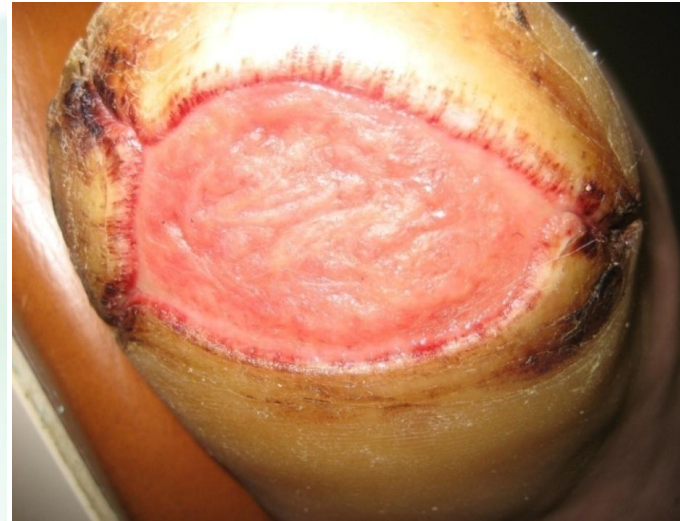

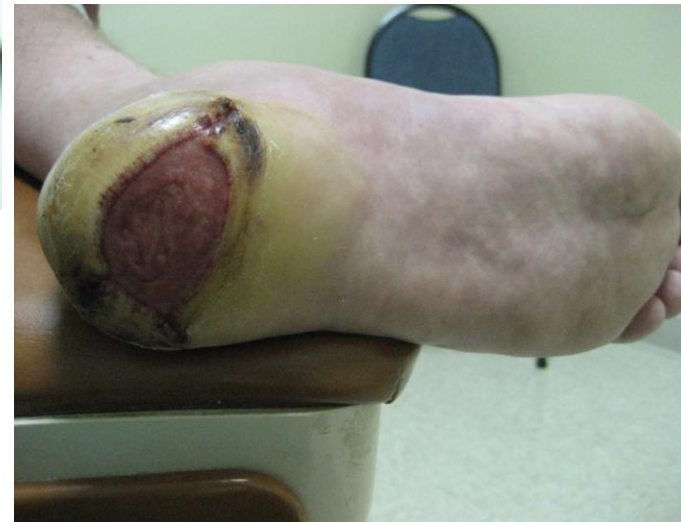

09/21/2006





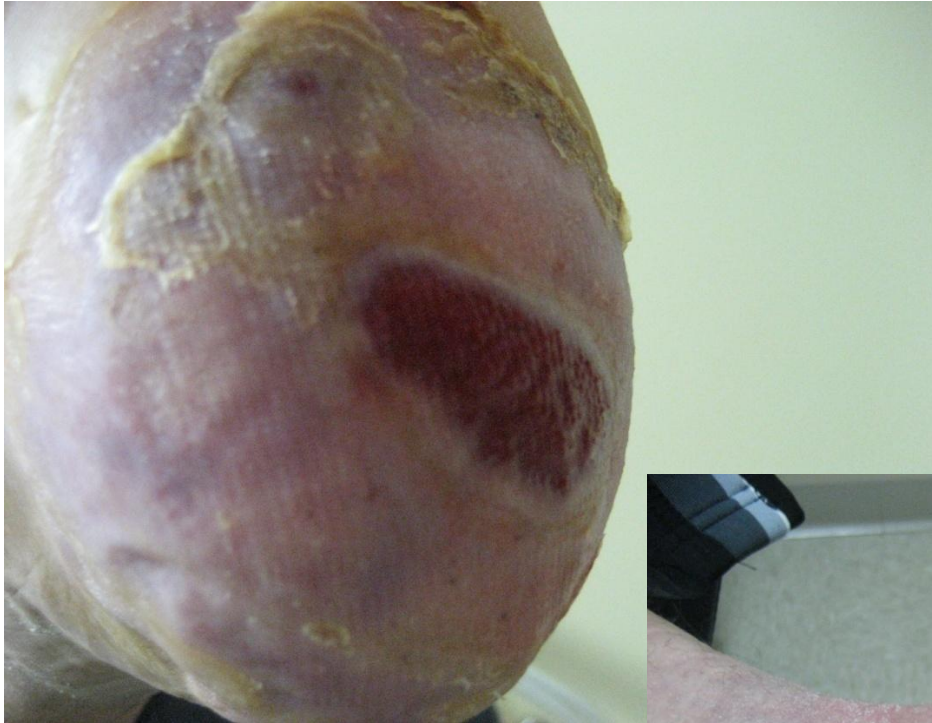

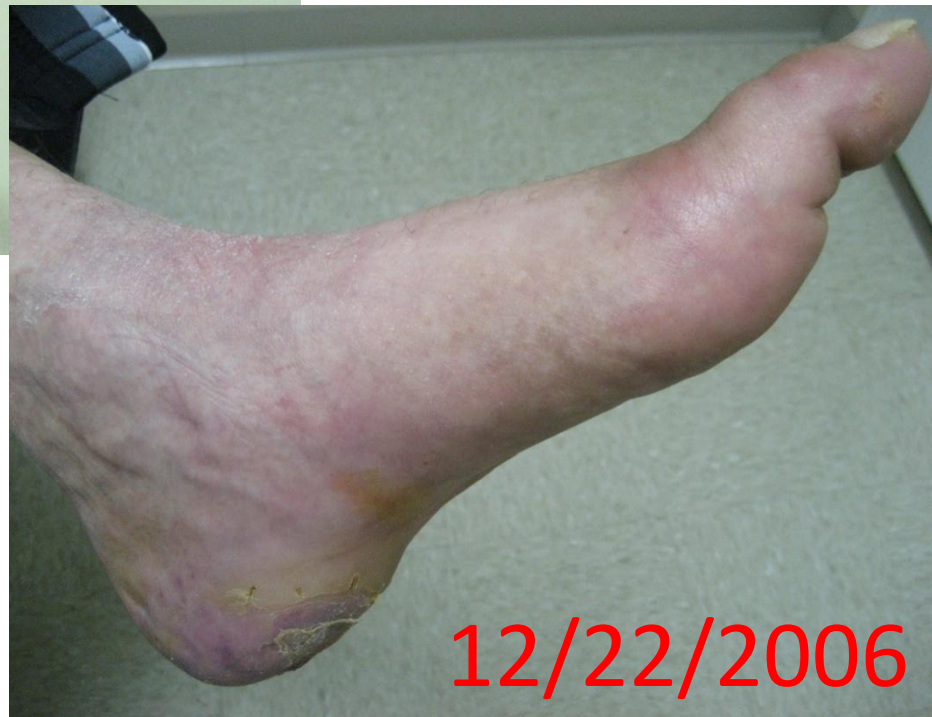

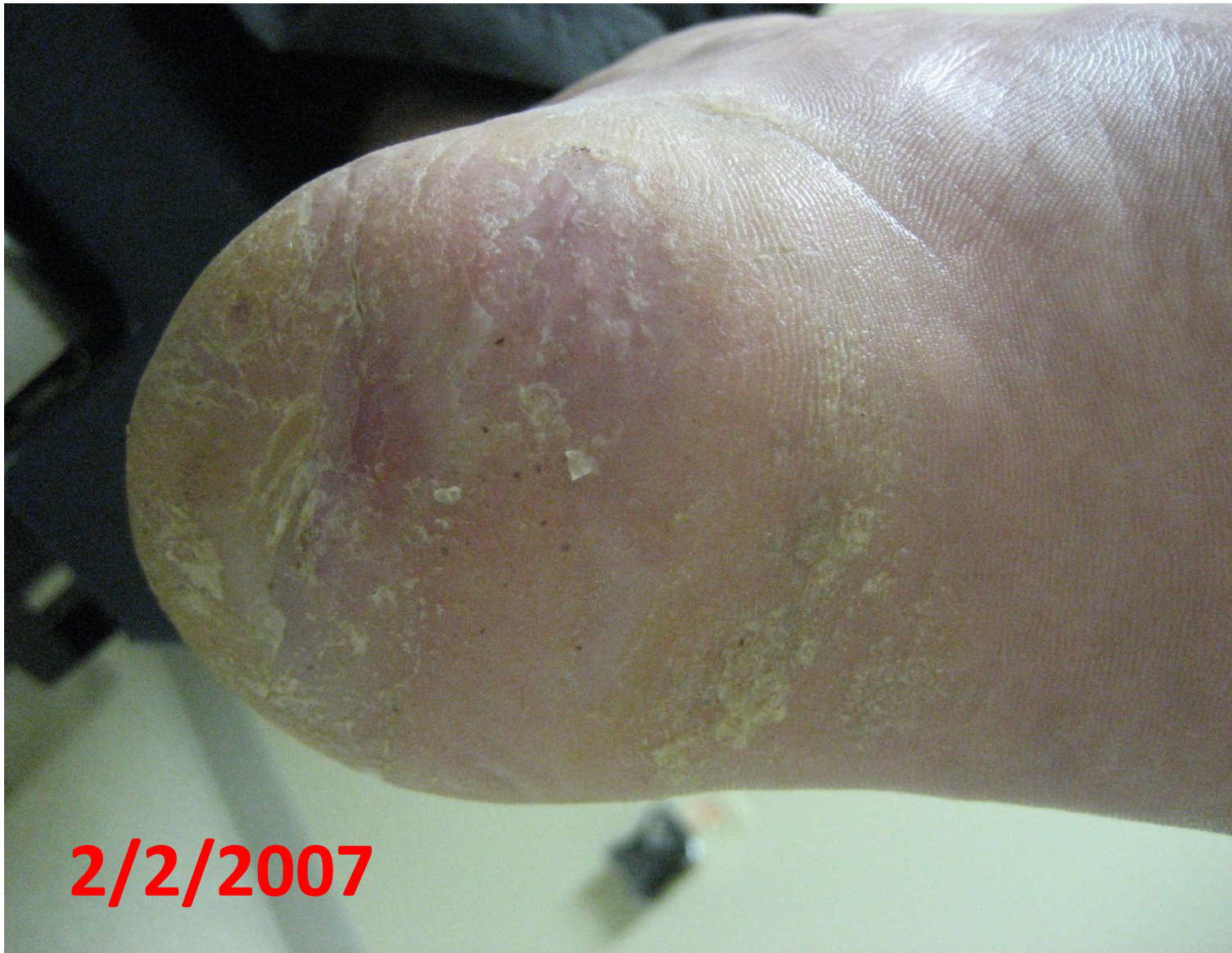

Case Six



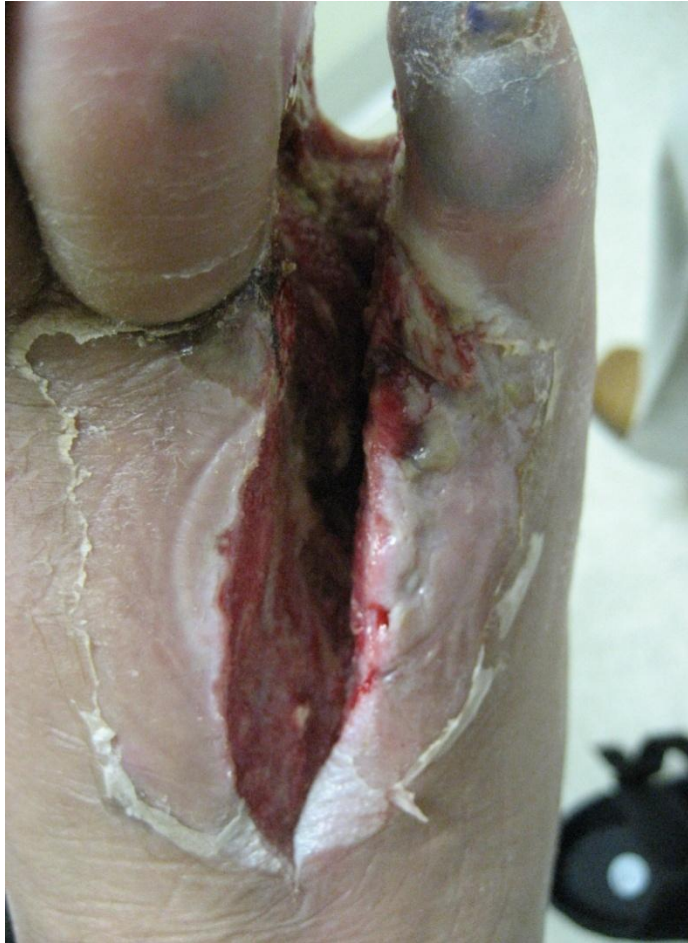

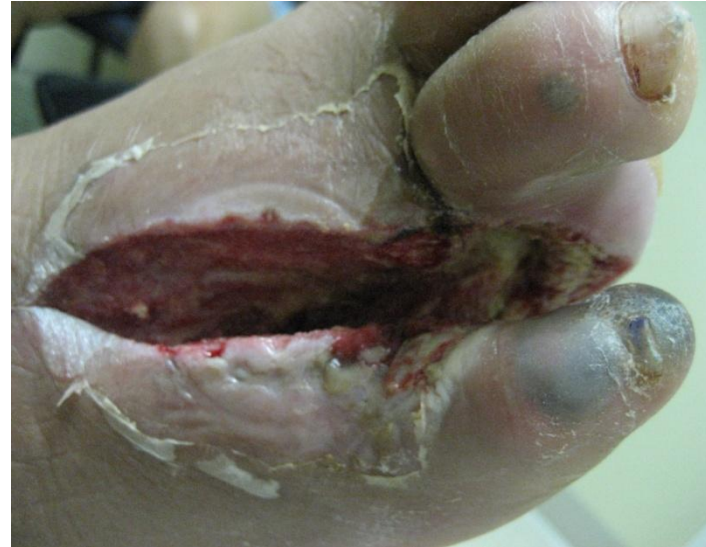

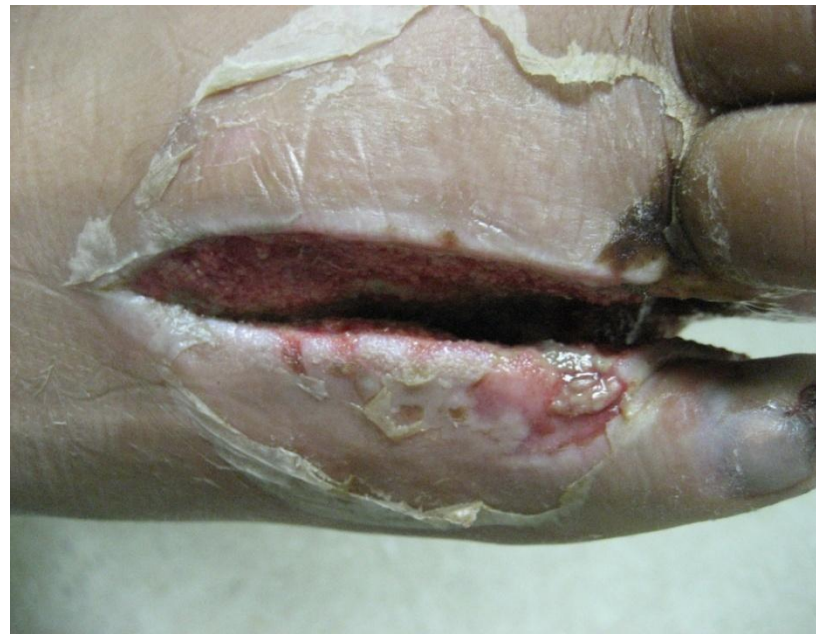

07/29/2008





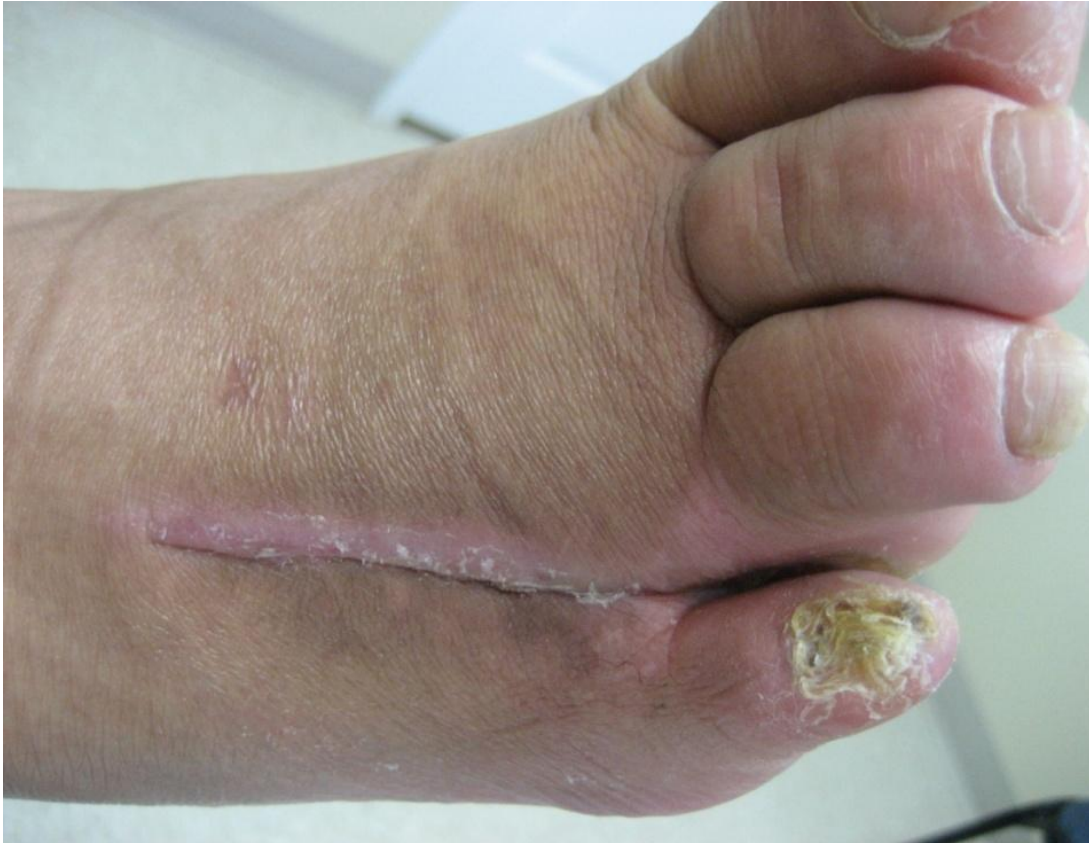

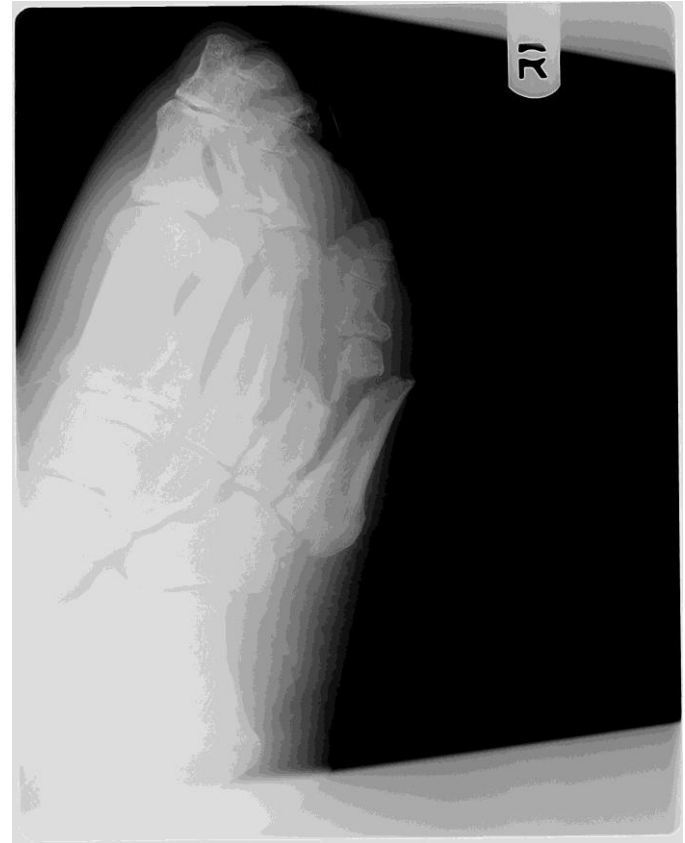

10/31/2008